# Journal of Oral Health & Dentistry

JOHD, 2(1): 68-73

www.scitcentral.com



# **Review Article: Open Access**

# Hunt for Optimal Palatal Expansion in Adults (MARPE): A Review

Kolge NE<sup>\*</sup>, Joshi DD, Patni VJ, Ravindranath VK, Daga PN and Madhaswar AB

\*Department of Orthodontics, MGM Dental College & Hospital, Navi Mumbai, Maharshtra, India.

Received December 04, 2018; Accepted December 20, 2018; Published February 21, 2019

#### ABSTRACT

Traditionally, cases with transverse maxillary expansion are treated with rapid palatal expansion (RPE). As conventional RPE appliances transmit forces using teeth as handles, alveolar bone bending and dental tipping is unavoidable. This is more prominently appreciated in older individuals' due to nearly ossified mid palatal suture causing reduction in the amount of skeletal expansion achieved. Miniscrew Assisted Rapid Palatal Expansion (MARPE) appliances have been developed which confine transverse forces of the appliance to the midpalatal suture and minimizes dental side effects; thus, making them suitable for use in older patients. This paper is a review of the appliance design, appropriate location for placement of miniscrews, insertion technique, activation schedule, post-expansion assessment parameters, etc.

Keywords: MARPE, Rapid palatal expansion, Maxillary skeletal expansion, Maxillary constriction

Abbreviations: MARPE: Miniscrew Assisted Rapid Palatal Expansion; RPE: Rapid Palatal Expansion; TAD: Temporary Anchorage Devices

#### INTRODUCTION

Traditionally, cases with transverse maxillary expansion are treated with rapid palatal expansion (RPE) that are a combination of orthopedic and dental expansion which is used to correct skeletal disharmony [1,2].

Though, many types of RPE appliances have been developed, the principal essentially remain the same [3-5].

As conventional RPE appliances transmit forces using teeth as handles, alveolar bone bending and dental tipping is unavoidable. This is more prominently appreciated in older individuals due to nearly ossified mid palatal suture causing reduction in the amount of skeletal expansion achieved [6,7].

RPE also leads to clockwise rotation of mandible and opening of the bite. Not much earlier, Miniscrew Assisted Rapid Palatal Expansion (MARPE) appliances have been developed which confine transverse forces of the appliance to the midpalatal suture and minimizes dental side effects; thus, making them suitable for use in older patients [5,8].

MARPE is a simple modification of the conventional RPE appliance; the main difference is the incorporation of several miniscrews to maximize expansion of the underlying basal bone and minimize dental side effects. MARPE was first introduced by Lee et al. [9] in 2010 reported successful expansion of the maxilla through opening of the midpalatal suture.

Stress distribution trajectories are mainly along three buttresses in the maxilla; namely zygomaticomaxillary, nasomaxillary and pterygomaxillary [10]. Major disadvantages of conventional RPE appliances include tipping of anchor teeth [11], limited skeletal movements [12], undesirable tooth movement [13], root resorption [14], bony dehiscence's and fenestrations as well as post expansion relapse [15].

Thus, MARPE appliance is beneficial in adult patients with more sutural resistance to skeletal expansion and even in young patients by minimizing or even preventing dental tipping thus avoiding further increase in the vertical dimension and other aforementioned side effects.

**Corresponding author**: Neeraj Eknath Kolge, Post Graduate Student, Department of Orthodontics, MGM Dental College & Hospital, Navi Mumbai, Maharshtra, India, Tel: +918237239060; E-mail: neerajkolge11@gmail.com

**Citation:** Kolge NE, Joshi DD, Patni VJ, Ravindranath VK, Daga PN, et al. (2019) Hunt for Optimal Palatal Expansion in Adults (MARPE): A Review. J Oral Health Dent, 2(1): 68-73.

**Copyright:** ©2019 Kolge NE, Joshi DD, Patni VJ, Ravindranath VK, Daga PN, et al. This is an open-access article distributed under the terms of the Creative Commons Attribution License, which permits unrestricted use, distribution, and reproduction in any medium, provided the original author and source are credited.

# APPLIANCE DESIGN

Various MARPE designs [16-18] have been recommended by many authors; without any dental support (exclusively bone borne), with support from teeth (teeth-bone borne) and with use of two/four mini screws (Figure 1).

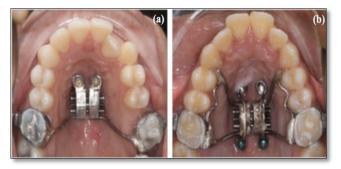

Figure 1. MARPE designs.

They can be prefabricated [19,20] (commercially available like MSE, etc.) or can be made in the laboratory [21].

#### Location of mini screws

Factors like convenient access, low risk of damage to the surrounding anatomical structures [22-24], high quality cortical bone and thin mucosa confirming adequate stability [25,26] makes paramedian area (3 mm lateral to the suture in 1st premolar region) the most appropriate site for placement of mini screws [27-29] (Figure 2).

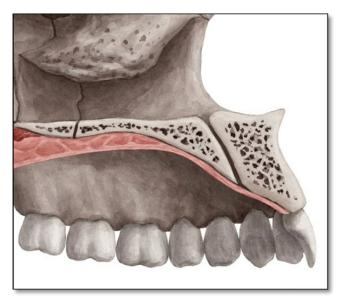

Figure 2. Sites for placing mini screws.

# **INSERTION TECHNIQUE**

Temporary Anchorage Device (TAD) placement with a conventional straight driver or an engine mounted driver problematic sometimes for the reasons of directional control and lack of torque to drive the implant in hard palatal bone. A dedicated palatal driver (L'il One, FavAnchorTM SAS, India) can be used to maintain adequate insertion angulation and torque while placing the mini screws. This unique design of the driver makes it very convenient to place the palatal implants with great ease and precision (Figure 3).



Figure 3. Mini screw.

# Activation protocol/schedule

Activation initially is done for 2 turns/day till development of diastema, followed by 1 turn/day till sufficient expansion has been achieved [16]. Activation schedule was followed as described below **(Table 1)** [17]:

 Table 1. Activation schedule.

Age of the patient	Initial expansion rate	Expansion rate after opening of the diastema
Early teens	3 turns/week	3 turns/week
Late teens	1 turn/day	1 turn/day
Adults	2 turns/day	1 turn/day
Older patients (>30 years)	>2 turns/day	1 turn/day

# Post-expansion assessment

Post expansion transverse measurements of frontonasal area, zygomatic arch and nasal cavity should be recorded and compared to the pre-treatment values to evaluate and compare the skeletal changes. Maximum expansion is usually seen in the nasal cavity [30] followed by zygomatic arch and frontonasal area (Figure 4).

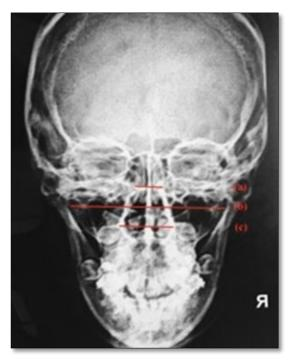

Figure 4. Areas showing expansion.

# DISCUSSION

Various types of RPE appliances; tooth and tooth-tissue borne are available [3,4,31]. Due to maturation and adjacent articulations in the midpalatal suture region [32,33]; palatal expansion in non-growing individuals has been shown to be less fruitful as compared to RPE in younger individuals [34-36]. This potential risk of tooth-borne appliances has been recognized in the literature and linked to resorption of buccal cortical bone, fenestrations, and gingival retraction [37].

Age is a vital factor in successful accomplishment of skeletal effects, as palatal expansion rapidly becomes inefficient after the early teens [1,38]. Thus, it was then believed that surgery is the only option for orthopedic transverse correction [5]. Though, there are a few studies which show successful expansion in adults [4,39,40], there are still doubts whether they will represent general clinical situations.

Mouth breathing is a significant problem caused by nasomaxillary deficiency [41]; studies demonstrate that orthopedic expansion can change the breathing pattern to nasal breathing [42,43]. RPE increases the nasal cavity volume [30,44], nasopharynx volume [45,46] and cross-sectional areas of the upper airway [47].

More recent MARPE cases provide a clear picture using measurements from computed tomography [40,48] Rigid interdigitation of palate in adults previously compelled clinician to perform limited lateral and midline osteotomies combined with fixed palatal expanders (SARPE) to effectively expand the maxillary skeletal base [49,50]. However, SARPE approach is a more invasive procedure; increases risk and the treatment costs for the patient [51,52]. The skeletal gain with MARPE appliances has been variable and was reported by Clement [53] as 61% of total expansion and was higher than that reported by Proffit [5] (50%), Kartalian et al. [54] (40%), Lim et al. [55] (43.2%) and Garrett et al. [56] (55%). This can be attributed to the better anchorage potential of miniscrews which Lee et al. [57] in 2017 in their FEM study claim can be enhanced by bicortical engagement of palatal miniscrews. Tausche et al. [58] has documented that in their sample, 85%-91% of expansion achieved was skeletal in nature which can be ascribed to surgical intervention done along with MARPE. Dental tipping in the buccal direction has been reported in previous studies of conventional RPE8 as well as MARPE [59]. Gurgel et al. [49] and Garib et al. [60] also reported some amount of buccal tipping with MARPE. Thus, using a MARPE appliance, some amount of buccal tipping is inevitable though much less as compared to RPE, as teeth are still used as anchor units alongside miniscrews. Tendency of buccal tipping is directly proportional to resistance exerted by midpalatal suture. Moon et al. [27] in 2010 and later Kolge et al. [21] in 2018 reported greater changes in the degree of molar inclination than that of premolar inclination. The higher density of the buccal cortical bone in the maxillary canine and premolar regions might have resulted in the greater buccal inclination of the first molar in comparison with that of the first premolar [59,61,62].

A conventional RPE is advantageous compared to MARPE appliances as they can be placed or removed in the outpatient clinic, does not usually require administration of local anesthesia and are economical [51]; while placement of a MARPE appliance can be time consuming. Hygiene can be better maintained with MARPE appliances as compared to the conventional RPE appliances; since they were smaller in size, have less food retentive areas and permit better brushing and flossing [63].

Though, some claim MARPE to be more efficacious than conventional RPE [8,15,64], Lagravere [8] in 2010 evaluated and compared treatment efficiency between MARPE and conventional RPE devices and affirmed that both have a similar skeletal expansion potential. Thus, he further said, the decision to use a MARPE device should be based on operator preference and specific patient variables missing/compromised anchor units. like MARPE independent of any anchor units also allows a full bonded orthodontic therapy to be done at the same time as expansion. MARPE has been proved to be a viable treatment modality to correct a transverse maxillary deficiency in adults; with a considerably good success rate [9,16,53,59,65] and stability [8,51,60,64-66].

While zygomatic arch expanded to a lesser extent, expansion of nasal cavity was much more evident, and thus can result in improvement of nasal breathing owing to increased air flow. Thus, by effectively increasing the nasal cavity volume, treatment with a MARPE appliance can improve the constricted airway, thus aiding in long-term stability [18,67,68].

# CONCLUSION

Expansion achieved in the cases treated by MARPE is majorly skeletal expansion, as the appliance is a tooth-andtissue borne appliance. It can be used in young adults from late teens to mid-twenties and exhibits a high success in this particular age group. Clinical observations suggest that MARPE prevents many of the adverse effects of RPE and should be considered as a preferred and effective alternative for the same.

# REFERENCES

- McNamara JA Jr, Brudon WL (2001) Orthodontics and dentofacial orthopedics. Needham, Mass: Needham Press.
- Graber L, Vanarsdall R Jr, Vig K (2012) Orthodontics: current principles and techniques. 5<sup>th</sup> Edn. Philadelphia: Elsevier.
- 3. Bench RW (1998) The quad helix appliance. Semin Orthod 4: 231-237.
- 4. Handelman CS, Wang L, Gole EA, Haas AJ (2000) Non-surgical rapid maxillary expansion in adults: Report on 47 cases using the Haas expander. Angle Orthod 70: 129-144.
- Proffit WR, Fields HW Jr, Sarver DM (2007) Contemporary orthodontics. 4<sup>th</sup> Edn. Philadelphia: Elsevier.
- Garrett BJ, Caruso JM, Rungcharassaeng K, Farrage JR, Kim JS, et al. (2008) Skeletal effects to the maxilla after rapid maxillary expansion assessed with cone-beam computed tomography. Am J Orthod Dentofacial Orthop 134: 8-9.
- 7. Basiftci FA, Karaman AI (2002) Effects of a modified acrylic bonded rapid maxillary expansion appliance and vertical chin cap on dentofacial structures. Angle Orthod 72: 61-71.
- Lagravere MO, Carey J, Heo G, Toogood RW, Major PW (2010) Transverse, vertical and anteroposterior changes from bone-anchored maxillary expansion vs. traditional rapid maxillary expansion: A randomized clinical trial. Am J Orthod Dentofacial Orthop 137: 1-12.
- Lee KJ, Park YC, Park JY, Hwang WS (2010) Mini screw assisted nonsurgical palatal expansion before orthognathic surgery for a patient with severe mandibular prognathism. Am J Orthod Dentofacial Orthop 137: 830-839.

- MacGinnis M, Chu H, Youssef G, Wu KW, Machado AW, et al. (2014) The effects of micro-implant assisted rapid palatal expansion (MARPE) on the nasomaxillary complex: A finite element method (FEM) analysis. Prog Orthod 15: 52.
- 11. Shapiro PA, Kokich VG (1988) Uses of implants in orthodontics. Dent Clin North Am 32: 539-550.
- 12. Smalley WM, Shapiro PA, Hohl TH, Kokich VG, Branemark PI (1988) Osseo-integrated titanium implants for maxillofacial protraction in monkeys. Am J Orthod Dentofacial Orthop 94: 285-295.
- 13. Erverdi N, Okar I, Kucukkeles N, Arbak S (1994) A comparison of two different rapid palatal expansion techniques from the point of root resorption. Am J Orthod Dentofacial Orthop 106: 47-51.
- 14. Parr JA, Garetto LP, Wohlford ME, Arbuckle GR, Roberts WE (1997) Sutural expansion using rigidly integrated endosseous implants: An experimental study in rabbits. Angle Orthod 67: 283-290.
- Harzer W, Reusser L, Hansen L, Richter R, Nagel T, et al. (2010) Minimally invasive rapid palatal expansion with an implant-supported hyrax screw. Biomed (Berl) 55: 39-45.
- 16. Kim KB, Helmkamp ME (2012) Mini screw implantsupported rapid maxillary expansion. J Clin Orthod 4: 608-612.
- Carlson C, Sung J, McComb RW, Machado AW, Moon W (2016) Microimplant-assisted rapid palatal expansion appliance to orthopedically correct transverse maxillary deficiency in an adult. Am J Orthod Dentofac Orthop 149: 716-728.
- Moon W, Machado A (2013) Interview with Won Moon. Dent Press J Orthod 18: 12-28.
- MacGinnis M, Chu H, Youssef G, Wu KW, Machado AW, et al. (2014) The effects of micro-implant assisted rapid palatal expansion (MARPE) on the nasomaxillary complex - A finite element method (FEM) analysis. Prog Orthod 29: 47-52.
- Suzuki H, Moon W, Previdente LH, Suzuki SS, Garcez AS, et al. (2016) Mini screw assisted rapid palatal expander (MARPE): The quest for pure orthopedic movement. Dent Press J Orthod 21: 17-23.
- Kolge NE, Patni VJ, Potnis SS, Kate SR, Fernandes FS, et al. (2018) Pursuit for optimum skeletal expansion: Case reports on mini screw assisted rapid palatal expansion (MARPE). J Orthod Endod 4: 9.
- 22. Marquezan M, Nojima LI, Freitas AOA, Baratieri C, Alves Jr M, et al. (2012) Tomographic mapping of the hard palate and overlying mucosa. Braz Oral Res 26: 36-42.

- 23. Lombardo L, Gracco A, Zampini F, Stefanoni F, Mollica F (2010) Optimal palatal configuration for mini screw applications. Angle Orthod 80: 145-152.
- 24. Kyung SH, Hong SG, Park YC (2003) Distalization of maxillary molars with a midpalatal mini screw. J Clin Orthod 37: 22-26.
- 25. Kang S, Lee SJ, Ahn SJ, Heo MS, Kim TW (2007) Bone thickness of the palate for orthodontic miniimplant anchorage in adults. Am J Orthod Dentofac Orthop 131: 74-81.
- 26. King KS, Lam EW, Faulkner MG, Heo G, Major PW (2007) Vertical bone volume in the paramedian palate of adolescents: A computed tomography study. Am J Orthod Dentofac Orthop 132: 783-788.
- 27. Moon SH, Park SH, Lim WH, Chun YS (2010) Palatal bone density in adult subjects: Implications for miniimplant placement. Angle Orthod 80: 137-144.
- Kim HJ, Yun HS, Park HD, Kim DH, Park YC (2006) Soft-tissue and cortical-bone thickness at orthodontic implant sites. Am J Orthod Dentofac Orthop 130: 177-182.
- 29. Motoyoshi M, Yoshida T, Ono A, Shimizu N (2007) Effect of cortical bone thickness and implant placement torque on stability of orthodontic mini-implants. Int J Oral Maxillofac Implants 22: 779-784.
- Yılmaz A, Özçırpıcı AA, Erken S, Özsoy OP (2015) Comparison of short-term effects of mini-implant supported maxillary expansion appliance with two conventional expansion protocols. Eur J Orthod, pp: 1-9.
- 31. Mundstock KS, Barreto G, Meloti AF, Araujo MA, Santos-Pinto A, et al. (2007) Rapid maxillary expansion with the hyrax appliance: An occlusal radiographic evaluation study. World J Orthod 8: 277-284.
- 32. Persson M, Thilander B (1977) Palatal suture closure in man from 15 to 35 years of age. Am J Orthod 72: 42-52.
- 33. Melsen B, Melsen F (1982) The postnatal development of the palato-maxillary region studied on human autopsy material. Am J Orthod 82: 329-342.
- Melsen B (1975) Palatal growth studied on human autopsy material. A histologic microradiographic study. Am J Orthod 68: 42-54.
- 35. Melsen B (1972) A histological study of the influence of sutural morphology and skeletal maturation of rapid palatal expansion in children. Trans Eur Orthod Soc 48: 499-507.
- 36. Bazargani F, Feldmann I, Bondemark L (2013) Threedimensional analysis of effects of rapid maxillary

expansion on facial sutures and bones. Angle Orthod 83: 1074-1082.

- Silverstein K, Quinn PD (1997) Surgically-assisted rapid palatal expansion for management of transverse maxillary deficiency. J Oral Maxillofac Surg 55: 725-727.
- 38. Kerbs A (1964) Midpalatal suture expansion studies by the implant method over a seven year period. Rep Congr Eur Orthod Soc 40: 131-142.
- 39. Mew J (1997) Rapid maxillary expansion. Angle Orthod 67: 404.
- 40. Ghoneima A, Abdel-Fattah E, Hartsfield J, El-Bedwehi A, Kamel A, et al. (2011) Effects of rapid maxillary expansion on the cranial and circum-maxillary sutures. Am J Orthod Dentofac Orthop 140: 510-519.
- 41. Kilic N, Oktay H (2008) Effects of rapid maxillary expansion on nasal breathing and some naso-respiratory and breathing problems in growing children: A literature review. Int J Pediatr Otorhinolaryngol 72: 1595-601.
- 42. Giancotti A, Greco M (2008) The use of bonded acrylic expander in patient with open-bite and oral breathing. Eur J Paediatr Dent 9: 3-8.
- 43. Chung JC (2006) Redirecting the growth pattern with rapid maxillary expander and chin cup treatment: Changing breathing pattern from oral to nasal. World J Orthod 7: 236-253.
- 44. Smith T, Ghoneima A, Stewart K, Liu S, Eckert G, et al. (2012) Three-dimensional computed tomography analysis of airway volume changes after rapid maxillary expansion. Am J Orthod Dentofacial Orthop 141: 618-626.
- 45. Chang Y, Koenig LJ, Pruszynski JE, Bradley TG, Bosio JA, et al. (2013) Dimensional changes of upper airway after rapid maxillary expansion: A prospective conebeam computed tomography study. Am J Orthod Dentofacial Orthop 143: 462-470.
- 46. Kabalan O, Gordon J, Heo G, Lagravere MO (2010) Nasal airway changes in bone-borne and tooth-borne rapid maxillary expansion treatments. Int Orthod 160: 1-15.
- 47. Oliveira de Felippe NL, da Silveira AC, Viana G, Kusnoto B, Smith B, et al. (2008) Relationship between rapid maxillary expansion and nasal cavity size and airway resistance: Short- and long-term effects. Am J Orthod Dentofacial Orthop 134: 370-382.
- Ciuca MR, Pasini M, Galli V, Casani AP, Marchetti E, et al. (2009) Correlations between transversal discrepancies of the upper maxilla and oral breathing. Eur J Paediatr Dent 10: 23-28.

- 49. Gurgel JA, Tiago CM, Normando D (2014) Transverse changes after surgically assisted rapid palatal expansion. Int J Oral Maxillofac Surg 43: 316-322.
- Kretschmer WB, Baciut G, Maciut M, Zoder K, Wnagerin K (2010)Stability of Le Fort I osteotomy in bimaxillary osteotomies: Single-piece versus 3-piece maxilla. J Oral Maxillofac Surg 68: 372-380.
- 51. Koudstaal MJ, Wolvius EB, Schulten AJM, Hop WCJ, Van der Wal KG (2009) Stability, tipping and relapse of bone-borne versus tooth-borne surgically assisted rapid maxillary expansion; a prospective randomized patient trial. Int J Oral Maxillofac Surg 38: 308-315.
- 52. Maltagliati LA, Myiahira YI, Fattori L, Filho LC, Cardoso M (2013) Transversal changes in dental arches from non-extraction treatment with self-ligating brackets. Dental Press J Orthod 18: 39-45.
- 53. Clement EA, Krishnaswamy NR (2017) Skeletal and dento-alveolar changes after skeletal anchorage-assisted rapid palatal expansion in young adults: A cone beam computed tomography study. APOS Trends Orthod 7: 113-119.
- 54. Kartalian A, Gohl E, Adamian M, Enciso R (2010) Cone-beam computerized tomography evaluation of the maxillary dentoskeletal complex after rapid palatal expansion. Am J Orthod Dentofacial Orthop 138: 486-492.
- 55. Lim HM, Park YC, Lee KJ, Kim KH, Choi YJ (2017) Stability of dental, alveolar and skeletal changes after miniscrew-assisted rapid palatal expansion. Korean J Orthod 47: 313-322.
- 56. Garrett BJ, Caruso JM, Rungcharassaeng K, Farrage JR, Kim JS, et al. (2008) Skeletal effects to the maxilla after rapid maxillary expansion assessed with cone-beam computed tomography. Am J Orthod Dentofacial Orthop 134: 8-9.
- Lee RJ, Moon W, Hong C (2017) Effects of monocortical and bicortical mini-implant anchorage on bone-borne palatal expansion using finite element analysis. Am J Orthod Dentofacial Orthop 151: 887-897.
- Tausche E, Hansen L, Hietschold V, Lagravère MO, Harzer W (2007) Three-dimensional evaluation of surgically assisted implant bone-borne rapid maxillary expansion: A pilot study. Am J Orthod Dentofacial Orthop 131: 92-99.
- 59. Christie KF, Boucher N, Chung CH (2010) Effects of bonded rapid palatal expansion on the transverse dimensions of the maxilla: A cone-beam computed tomography study. Am J Orthod Dentofacial Orthop 137: 79-85.

- 60. Garib DG, Henriques JF, Janson G, deFreitas MR, Fernandes AY (2006) Periodontal effects of rapid maxillary expansion with tooth-tissue-borne and toothborne expanders: A computed tomography evaluation. Am J Orthod Dentofacial Orthop 129: 749-758.
- Rungcharassaeng K, Caruso JM, Kan JY, Kim J, Taylor G (2007) Factors affecting buccal bone changes of maxillary posterior teeth after rapid maxillary expansion. Am J Orthod Dentofacial Orthop 132: 421-428.
- 62. Corbridge JK, Campbell PM, Taylor R, Ceen RF, Buschang PH (2011) Transverse dentoalveolar changes after slow maxillary expansion. Am J Orthod Dentofacial Orthop 140: 317-325.
- 63. Lee TC, McGrath CP, Wong RW, Rabie AB (2008) Patient's perceptions regarding microimplant as anchorage in orthodontics. Angle Orthod 78: 228-233.
- 64. Garib DG, Navarro RDL, Francischone CE, Oltramari PV (2008) Rapid maxillary expansion using palatal implants. J Clin Orthod 42: 665-671.
- 65. Park JJ, Park YC, Lee KJ, Cha JY, Tahk JH, et al. (2017) Skeletal and dentoalveolar changes after mini screw-assisted rapid palatal expansion in young adults: A cone-beam computed tomography study. Korean J Orthod 47: 77-86.
- 66. Choi SH, Shi KK, Cha JY, Park YC, Lee KJ (2016) Nonsurgical mini screw-assisted rapid maxillary expansion results in acceptable stability in young adults. Angle Orthod 86: 713-720.
- 67. Ngan P, Moon W (2015) Evolution of Class III treatment in orthodontics. Am J Orthod Dentofacial Orthop 148: 22-36.
- 68. Moon W, Khulla R (2014) Class III orthopedic treatment with skeletal anchorage. Potomac, Md: Bentham eBooks, pp: 116-150.