International Journal of Medical & Clinical Imaging

IJMCI, 5(2): 156 www.scitcentral.com



ISSN: 2573-1084

Image Article: Open Access

The Clinical and Dermoscopy Aspect of Trichodysplasia Spinulosa: A New Image

Rasso A*, Boukhari K, Baybay H, Elloudi S and Mernissi FZ

Department of Dermatology, CHU Hassan II Fez, Morocco.

Received February 13th, 2020; Revised February 15th, 2020; Accepted February 17th, 2020

A 67 years old men, HIV-positive, he had consulted after the appearance of a lesion in the nose 3 months ago, asymptomatic. Dermatological examination showed an erythematous plaque with hyperkeratotic pilar papules with an appearance of strawberry. The dermoscopy objected a cylindrical keratosis of about 2 mm immersed from each pilar follicle, with erythematous background (**Figure 1**).

Spinular trichodysplasia (TS) or Trichodysplasia spinulosa, a human polymavirus is a very rare skin disease that occurs only in immunocompromised patients. It is caused by a human polymavirus infection. This disease was first observed in 1995 in a kidney transplant patient. It is characterized by the appearance of indurated follicular papules and keratin spicules measuring 1 to 3 mm in length. These lesions are mainly located on the face and ears and more rarely on the scalp, trunk and limbs. The treatment is topical cidofovir.

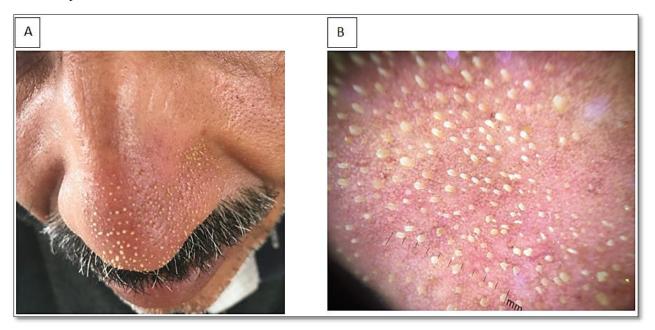

Figure 1. A) Clinical appearance of Trichodysplasie spinuleuse B) Dermoscopy with hyperkeratotic follicular papules.

Corresponding author: Asmae Rasso, Department of Dermatology, CHU Hassan II Fez, Morocco, Tel: 00 212 672314910; E-mail: rassoasmae@gmail.com

Citation: Rasso A, Boukhari K, Baybay H, Elloudi S & Mernissi FZ (2020) The Clinical and Dermoscopy Aspect of Trichodysplasia Spinulosa: A New Image. Dermatol Clin Res, 5(2): 156.

Copyright: ©2020 Rasso A, Boukhari K, Baybay H, Elloudi S & Mernissi FZ. This is an open-access article distributed under the terms of the Creative Commons Attribution License, which permits unrestricted use, distribution, and reproduction in any medium, provided the original author and source are credited.