

Anesthetic Implications during Left Atrial Appendage Device Closure for Non-Valvular Atrial Fibrillation

Dinesh Kumar*

*Department of Cardiac, Vascular and Thoracic Anesthesia, JSS Hospital and Medical College, India.

Received April 15, 2019; Accepted May 15, 2019; Published August 05, 2019

ABSTRACT

Atrial fibrillation is the most common arrhythmia associated with significant mortality and morbidity secondary to thromboembolism. To prevent this thrombo-embolism oral anticoagulation therapy is the recommended treatment. In patients with contraindications to oral anticoagulation therapy, percutaneous left atrial appendage occlusion device is indicated. TEE is essential to guide in all the stages of LAA device deployment.

Keywords: Atrial fibrillation, Transoesophageal echocardiography, Left atrial appendage occlusion device, Amplatzer cardiac plug

INTRODUCTION

Atrial fibrillation (AF) is the most common sustained cardiac arrhythmia encountered in clinical practice. The incidence is around 3-5% in the age group of 65-75 years and increasing to >8% in patients more than 80 years. It is associated with increased mortality and morbidity. One of its most devastating complications is stroke secondary to thromboembolism. Overall, AF accounts for 15-20% of strokes in the general population and for up to 30% in patients over the age group of 80 years. If untreated, the risk of stroke is 3-5% per year in patients with non-valvular AF (NVAf) [1-3]. To prevent this, oral anticoagulation (OAC) is the treatment of choice [4]. This anticoagulant therapy has been proven to effectively prevent thromboembolic strokes, but increases the risk of serious bleeding, which has an incidence of 2-4% per year [5]. In addition, these drugs have a small therapeutic window, several foods and drug interactions and require frequent blood testing, which makes this therapy inconvenient to many patients. Novel OACs are also associated with increased bleeding and gastric intolerance [6]. So far, neither pharmacological cardioversion nor radio-frequency catheter ablation has been proven to eliminate the indication for long-term OAC therapy [7,8]. Hence, alternative treatment options are essential. Left atrial appendage (LAA) occlusion device is one such option in patients where OAC is contraindicated. CHA2DS2-VASc score is used to assess the risk of stroke in patients with AF. If the score is >2 it is an indication to start OAC therapy [9]. HAS-BLED is a scoring system developed to assess 1 year risk of major bleeding in patients taking anticoagulants with atrial fibrillation. If the score is >3 then

the patient is at high risk for bleeding, one has to be cautious [10].

ANESTHETIC CONSIDERATIONS AND DISCUSSION

Atrial fibrillation is a common arrhythmia frequently seen during the perioperative period in patients undergoing surgery. Usually new onset atrial fibrillation is uncommon during the perioperative period. The rapid rates of new onset AF or pre-existing AF may be precipitated by several factors, including sepsis, dyselectrolytemia like hypokalemia, hypomagnesimemia and acid-base abnormalities, pulmonary complications like pulmonary embolism, hypoxia, hypovolemia, myocardial ischemia, etc. [11,12]. Elderly patients, diabetics, hypertensive, valvular heart disease, ventricular and atrial enlargement, thyrotoxicosis, diastolic heart failure is at higher risk of developing atrial fibrillation. Roger et al reported that the overall incidence of supraventricular tachycardia was estimated to be less than 1% and in those with an SVT, the incidence of AF and atrial flutter was 30% and 12%, respectively with only 20% of

Corresponding author: Dr. Dinesh Kumar, Assistant Professor and Consultant Cardiac Anesthesiologist, Department of Cardiac, Vascular and Thoracic Anesthesia, JSS Hospital and Medical College, Mysore-570011, Karnataka, India, Tel: 9663237722; E-mail: drdinu80@gmail.com

Citation: Kumar D. (2019) Anesthetic Implications during Left Atrial Appendage Device Closure for Non-Valvular Atrial Fibrillation. Int J Anaesth Res, 2(2): 39-43.

Copyright: ©2019 Kumar D. This is an open-access article distributed under the terms of the Creative Commons Attribution License, which permits unrestricted use, distribution, and reproduction in any medium, provided the original author and source are credited.

arrhythmias occurring intraoperatively [13]. Acute onset AF with hemodynamic instability is treated with DC cardioversion. Chronic AF with fast ventricular rate the treatment is to restore sinus rhythm, control ventricular rate, anticoagulation and treat the precipitating factors. To restore sinus rhythm DC cardioversion, pharmacological cardioversion with amiodarone, propafenone, flecainide, ibutilide or dofetilide are recommended. Amiodarone is preferred because not only it restores sinus rhythm; it also controls the ventricular rate. Recent evidence from randomized trials (AFFIRM, PIAF, RACE, STAF) [13-15] has shown that rate control is at least as effective as rhythm control in improving symptoms and functional capacity, particularly in those over 65 years of age. To control ventricular rate either β -blockers (atenolol, propranolol, metoprolol, esmolol) calcium channel blockers (Diltiazem, Verapamil) and Digoxin (In heart failure patients). To prevent thromboembolism anticoagulants like warfarin, NOVACs or heparin can be used.

NON-PHARMACOLOGICAL MANAGEMENT

A wide variety of non-pharmacological approaches now exist for managing AF and provide rhythm or rate control when drug treatment has failed. To control ventricular rate transcatheter AV junctional ablation with permanent pacemaker implantation or radio-frequency transcatheter AV junction modification. To restore sinus rhythm device therapy like atrial pacing or atrial defibrillators, ablation therapy like percutaneous pulmonary vein isolation or radio-frequency trigger or substrate ablation, operative procedure like Maze procedure, pulmonary vein isolation or His bundle ablation. To prevent thromboembolism there are left atrial appendage occlusion devices like Watchman, AMPLATZER cardiac plug and COHEREX WaveCrest are available. Surgical/thoracoscopic LA appendectomy and the epicardial LARIAT suture delivery device are also described. WATCHMAN is an FDA approved device for NVAf with contraindication for OAC therapy.

Anesthetic considerations avoid drugs causing tachycardia like ketamine, Glycopyrolate and pancuronium, avoid lighter plans of anesthesia, adequate analgesia is very essential- opioids like fentanyl preferred as they reduce the heart rate, induction agent either etomidate or propofol may be preferred, relaxant vecuronium, rocuronium or atracurium can be used. A defibrillator should be checked and kept ready. Amiodarone, β -blockers, calcium channel blockers and digoxin should be available. Hypokalemia, hypomagnesemia, hypoxia and acidosis, should be preoperatively corrected. ECG, BP monitoring- invasive BP preferred and central venous access should be secured.

Transoesophageal echocardiography (TEE) plays a very important role in all the stages of LAA occlusion device therapy. Before deployment, TEE is used to rule out any thrombus in the left atrium or LAA as it is a contraindication for deployment of the device. The presence of spontaneous

echo contrast is not a contraindication. Pre procedure, one has to define the morphology and dimensions of LAA. Morphologically, there are four types of LAA – chicken wing, cauliflower, windsock and cactus type. One has to assess the shape and size of the ostium, the width of the “landing zone” (area within the LAA where the device will be positioned), the length of the LAA, and, if possible, the number, shape and location of the lobes. Lobes are better defined with cardiac computed tomography or LA angiography. 3D echocardiography will also better define the shape and lobes of LAA, but due to irregular heart rate, artifacts are common. Live 3D will be more useful. Baseline left atrial dimensions is measured in anteroposterior and craniocaudal plane using mid-esophageal views at sector angle 0 and 120 degrees respectively. Ostial dimensions are noted in four mid-esophageal (ME) views: (i) 0°-20° four chamber view with slight flexion or withdrawal to open the LAA, (ii) 45°-60° aortic valve (AV) short axis view (SAX), (iii) 90° apical two chamber view, and (iv) 120-135° long-axis view with probe turned counterclockwise to open the subsidiary lobes. While using the ACP, the size is determined by the width of the landing zone. The LAA neck width (Landing zone) is typically measured 10 mm distal to the LAA ostium (**Figure 1**). 3-5 mm more than the largest diameter should be used to size the device. LA inflow and outflow has to be assessed initially, which may get altered following the device deployment. In the mitral valve, presence of any regurgitation and its peak velocity should be noted. The device is deployed using vascular access through the right femoral vein and then entering the left atrium through the transseptal puncture. Most important step during the procedure is transseptal puncture. TEE is very useful in guiding the puncture. Unlike transseptal puncture for balloon mitral valvotomy, the puncture is made in the inferior and posterior part of the fossa ovalis to get better alignment with the axis of LAA. The orthogonal views ME AV SAX and bi-caval views are used to guide the cardiologist during trans septal puncture. While puncturing the septum, it should be away from the AV in ME AV SAX view and toward inferior vena cava in bi-caval view (**Figure 2**). After the transseptal puncture, the patient is heparinised to maintain an ACT>250 s. TEE and contrast angiography of the LAA (right anterior oblique 30°/cranial 30°) are used to measure the LAA dimensions (ostium, neck width and depth) based on these measurements, the size of the device is chosen. The positioning of the device in the LAA cavity is ensured by TEE and fluoroscopy; the axis of the device should be in alignment with the major axis of LAA. Once in position, the device stability is confirmed by a Tug test, and complete sealing is verified by color Doppler imaging with lower Nyquist limits (**Figure 3**). Finally, the device is released from the delivery cable and possible complications such as compression of LUPV, impingement on the mitral valve, residual leak and new-onset mitral regurgitation or regional wall-motion abnormality of the lateral wall due to LCX compression to be excluded.

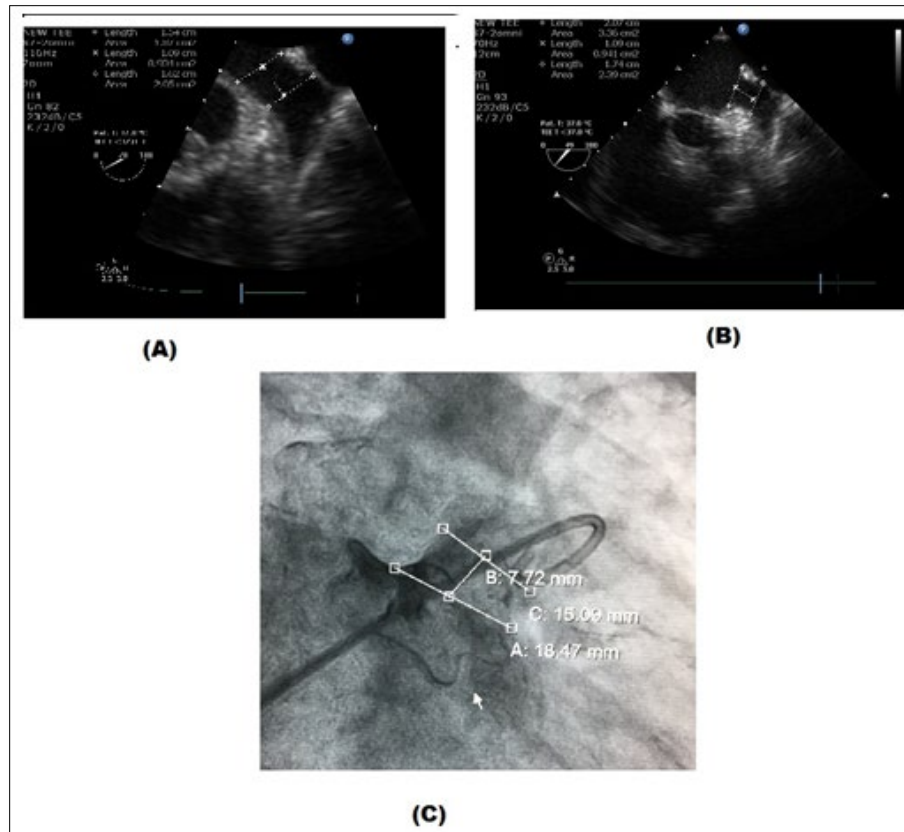

Figure 1. (A & B) TEE based and (C) LAA angiography based measurement of the landing zone to measure the size of the device to be deployed.

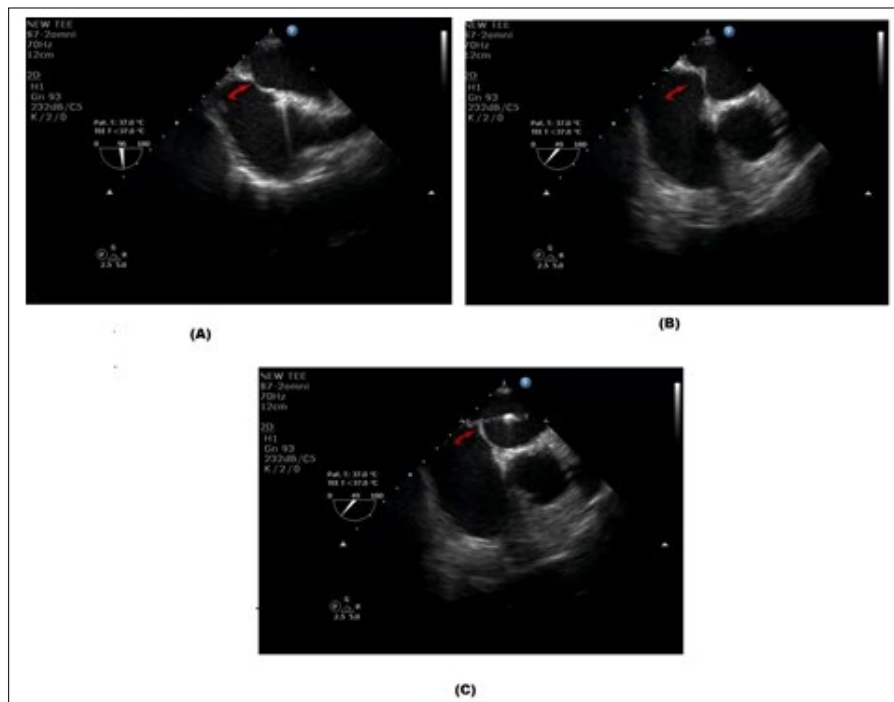

Figure 2. TEE guided trans-septal puncture (A) Mid-esophageal bi-caval view, (B) Mid-esophageal aortic valve short axis view and (C) guidewire across the interatrial septum.

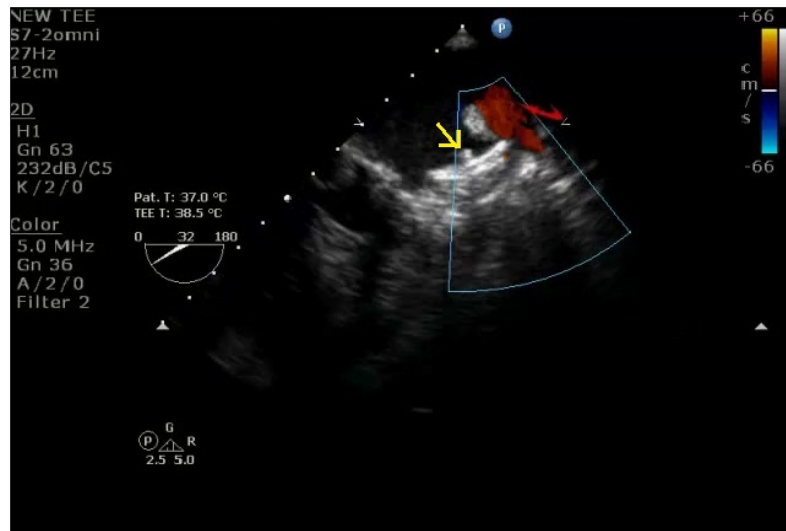

Figure 3. LAA aplatazer device in situ with left upper pulmonary vein.

Various devices like WATCHMAN, AMPLATZER cardiac plug and COHEREX WaveCrest are available. Surgical/thoracoscopic LA appendectomy and the epicardial LARIAT suture delivery device are also described. WATCHMAN is US FDA approved device for NVAF with contraindication for OAC therapy. Various complications are described during the procedure, such as device embolism, cardiac perforation, thrombus on the left atrial side of the device, pericardial effusion, residual flow across LAA, compression of LCX artery or superior pulmonary vein and CVA secondary to thrombus or air. As more and more patients are undergoing minimally invasive and percutaneous device closure, cardiac anesthesiologist should be well versed in echocardiographic imaging in the catheterization laboratory similar to the operating room. TEE-guided transseptal puncture will be the standard of care for left sided interventions such as LAA device closure, balloon mitral valvuloplasty or mitral clip.

CONCLUSION

The percutaneous LAA occlusion device has been shown to be a safe, efficacious and cost-effective strategy for stroke prevention in patients with NVAF with an increased risk of stroke and bleeding. TEE is useful to assess the suitability of the patient for device closure, to measure the size and select the device to be deployed, to guide during transseptal puncture and deployment of the device, to assess the stability of the device following deployment, and to rule out any complication following procedure and during long-term follow-up.

REFERENCES

1. Wolf PA, Abbott RD, Kannel WB (1991) Atrial fibrillation as an independent risk factor for stroke: The Framingham study. *Stroke* 22: 983-988.
2. Furberg CD, Psaty BM, Manolio TA, Gardin JM, Smith VE, et al. (1994) Prevalence of atrial fibrillation in elderly subjects - The Cardiovascular Health Study. *Am J Cardiol* 74: 236-241.
3. Go AS, Hylek EM, Phillips KA, Chang Y, Henault LE, et al. (2001) Prevalence of diagnosed atrial fibrillation in adults: National implications for rhythm management and stroke prevention: The Anticoagulation and Risk Factors in Atrial Fibrillation (ATRIA) study. *JAMA* 285: 2370-2375.
4. Camm AJ, Lip GY, De Caterina R, Savelieva I, Atar D, et al. (2012) 2012 focused update of the ESC Guidelines for the management of atrial fibrillation: an update of the 2010 ESC Guidelines for the management of atrial fibrillation developed with the special contribution of the European Heart Rhythm Association. *Europace* 14: 1385-1413.
5. Connolly SJ, Ezekowitz MD, Yusuf S, Eikelboom J, Oldgren J, et al. (2009) Dabigatran versus warfarin in patients with atrial fibrillation. *N Engl J Med* 361: 1139-1151.
6. Calkins H, Kuck KH, Cappato R, Brugada J, Camm AJ, et al. (2012) 2012 HRS/EHRA/ECAS expert consensus statement on catheter and surgical ablation of atrial fibrillation: Recommendations for patient selection, procedural techniques, patient management and follow-up, definitions, endpoints and research trial design. *Europace* 14: 528-606.
7. Lockwood SM, Alison JF, Obeyesekere MN (2011) Imaging the left atrial appendage prior to, during and after occlusion. *JACC Cardiovasc Imaging* 4: 303-306.
8. Wang Y, Di Biase L, Horton RP, Nguyen T, Morhanty P, et al. (2010) Left atrial appendage studied by

- computed tomography to help planning for appendage closure device placement. *J Cardiovasc Electrophysiol* 21: 973-982.
9. Olesen JB, Lip GY, Hansen ML, Hansen PR, Tolstrup JS, et al. (2011) Validation of risk stratification schemes for predicting stroke and thromboembolism in patients with atrial fibrillation: Nationwide cohort study. *BMJ* 342: d124.
 10. Pisters R, Lane DA, Nieuwlaat R (2010) A novel user-friendly score (HAS-BLED) to assess 1 year risk of major bleeding in patients with atrial fibrillation: The Euro Heart Survey. *Chest* 138: 1093-1100.
 11. Nathanson MH, Gajraj NM (1998) The peri-operative management of atrial fibrillation. *Anesthesia* 53: 665-676.
 12. Thompson A, Basler JR (2004) Perioperative cardiac arrhythmias. *Br J Anesth* 93: 86-94.
 13. Wyse DG, Waldo AL, DiMarco JP, Domanski MJ, Rosenberg Y, et al. (2002) A comparison of rate control and rhythm control in patients with atrial fibrillation. *N Engl J Med* 347: 1825-1833.
 14. Hohnloser SH, Kuck KH, Lilienthal J (2000) Rhythm or rate control in atrial fibrillation - Pharmacological intervention in atrial fibrillation (PIAF): A randomised trial. *Lancet* 356: 1789-1794.
 15. Carlsson J, Miketic S, Windeler J, Cuneo A, Haun S, et al. (2003). Randomized trial of rate-control versus rhythm-control in persistent atrial fibrillation: The Strategies of Treatment of Atrial Fibrillation (STAF) study. *J Am Coll Cardiol* 41: 1690-1696.